

## **Clinical Image**

## Disseminated Toxoplasmosis with Bone Marrow Involvement

## Collin K Chin<sup>1,2</sup> and Jill Finlayson<sup>1,3\*</sup>

<sup>1</sup>PathWest Laboratory Medicine Australia <sup>2</sup>Department of Hematology, Sir Charles Gairdner Hospital, Western Australia <sup>3</sup>University of Western Australia

\*Corresponding author: Jill Finlayson, PathWest Laboratory Medicine, QEII Medical Centre, Nedlands, Western Australia

**Received:** November 08, 2018; **Accepted:** November 21, 2018; **Published:** November 28, 2018

## **Clinical Image**

A 61-year-old man with acute lymphoblastic leukemia on maintenance oral mercaptopurine and methotrexate presented with confusion, night sweats and cough. Laboratory work-up showed pancytopenia with elevated inflammatory markers and liver enzymes. Computerized tomography showed trace pericardial fluid and small pleural effusions without evidence of infection. Broad-spectrum antimicrobial therapy was commenced and bone marrow (BM) biopsy was performed. The BM aspirate smear was hypocellular without evidence of haemophagocytosis or leukemic relapse. Examination demonstrated granulocytes with crescent-shaped intracellular inclusions with prominent oval nuclei (panels A/B, Giemsa stain). Trephine biopsy showed similar findings with

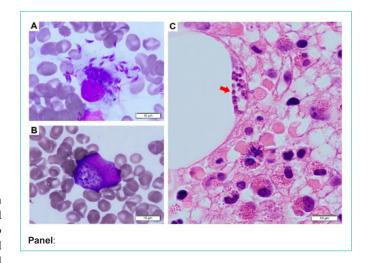

increased eosinophilic activity (panel *C*, hematoxylin & eosin stain). Serology was positive for Toxoplasma immunoglobulin M and immunoglobulin G of 5.0IU/mL (positive >3.0IU/mL). Polymerase chain reaction and sequencing analyses were positive for *Toxoplasma gondii*. Human immunodeficiency virus serology was negative. The patient deteriorated within 48 hours due to cardiac tamponade from disseminated toxoplasmosis and subsequently died.