## **Clinical Image**

# Brown-Black, Papular, Verrucous Lesion on the Face: What is Your Diagnosis?

### Ayse Serap Karadag\*, Emin Ozlu and Seyma Ozkanli

Department of Dermatology and Pathology, Istanbul Medeniyet University, Goztepe Research and Training Hospital, Turkey

\*Corresponding author: Ayse Serap Karadag, Department of Dermatology, Istanbul Medeniyet University, School of Medicine, Turkey, E mail: karadagaserap@gmail.com

**Received:** October 28, 2014; **Accepted:** October 31, 2014; **Published:** November 03, 2014

# **Clinical Image**

### History

A 70 years old male patient admitted to our clinic with a 10 years history brown, macular lesion that is  $1\times1,5$  cm in size and up on that lesion, a 1 year history, sharp edged, brown-black, verrucose, popular lesion that is protruded from the skin and is  $0.5\times0,5$  cm in size (Figure 1a).

Skin biopsy taken from the lesion revealed hyperkeratosis, acanthosis, scattered melanocytes in the epidermis and lymphocytes and macrophages in the superficial dermis, but didn't reveal any atypiaormitosis (Figure 1b).

### What is your diagnosis?

- a) Seborrheickeratosis
- b) Lentigomaligna
- c) Intradermalnevus
- d) Malignmelanoma
- e) Melanoacanthoma

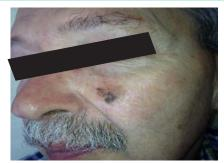

Figure 1a: Brown-black, maculopapular lesion that is 1x1,5 cm in size.

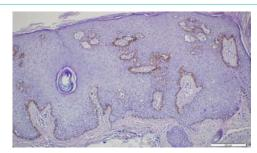

**Figure 1b:** Hyperkeratosis, acanthosis, scattered melanocytes in the epidermis and lymphocytes and macrophages in the superficial dermis, but didn't reveal anyatypiaormitosis.

### What is your treatment approach?

- a) Surgical excision
- b) Chemicalkoterization
- c) Cryotherapy
- d) Follow-up
- e) Mohssurgicalexcision

We applied cryotherapy two times, and then the entire lesion cured (Figure 1c).

# Diagnosis: Melanoacanthoma

Melanoacanthoma is a solitary benign skin tumor that is common with middle- old aged people and is usually placed on the head, trunk, lips or eyelids. Melanoacanthoma can imitate the clinical presentations of seborrheic keratosis and malign melanoma. But characteristic histopathological attributes allow differentiation of these 3 diseases. Recently, melanoacanthoma is thought to a rare variant of seborrheic keratosis rather than a distinct entity. Melanoacanthoma is a benign skin tumor, so it can be treated with curettage, cryotherapy or simple excision.

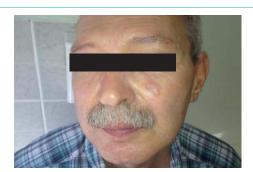

Figure 1c: Lesion regressed after cryotherapy treatment.