

Case Report

# Giant Left Ventricular Pseudoaneurysm

# Marek Brzezinski<sup>\*1</sup>, John D Mitchell<sup>2</sup>, Donald D. Glower<sup>3</sup>, Jasleen Kukreja<sup>4</sup>, Paul S. Pagel<sup>5</sup>, Katherine Grichnik<sup>6</sup>

<sup>1</sup>Department of Anesthesia and Perioperative Care, University of California, USA

<sup>2</sup> Department of Anesthesia and Critical Care, Harvard University, USA

<sup>3</sup> Department of Surgery, Duke University, USA

<sup>4</sup> Department of Surgery, University of California, USA

<sup>5</sup> Medical College of Wisconsin, Anesthesia Service

Clement J. Zablocki Veterans Affairs Medical Center Milwaukee West Indies

<sup>6</sup> Department of Anesthesiology, Duke University, USA

\*Corresponding author: Marek Brzezinski, MD PhD, Department of Anesthesia and Perioperative Care, University of California, San Francisco, VA Medical Center, 4150 Clement Street, San Francisco

Received: March 26, 2014; Accepted: April 10, 2014; Published: April 15, 2014

A 70 year-old woman was admitted for surgical repair of a giant left ventricular pseudoaneurysm that occupied the majority of the LV inferior wall (Figures 1 and 2). The patient initially presented two years before the current admission with an inferior wall myocardial infarction resulting from acute occlusion of the right coronary artery. A percutaneous coronary angioplasty of the occluded vessel was successful, but the inferior wall ruptured shortly after the procedure

## Abstract

A 70-year-old woman underwent left ventricle (LV) pseudoaneurysm resection and LV wall repair with a Hemashield patch (4 x 6 cm). The LV pseudoaneurysm represented an incidental finding in patient status post myocardial infarction two years prior. The patient underwent surgical pseudoaneurysm resection with a patch, and mitral valve annuloplasty. The wall of the pseudoaneurysm consisted of fibrous tissue and partially organized thrombus. Her postoperative course was uncomplicated. Transesophageal echocardiogram (TEE) is an important imaging technique in the management of pseudoaneurysm repair.

Keywords: Imaging; Ultrasound; Heart Pathology; Aneurysm.

and an emergent patch repair was required to close the defect. The patient recovered from this incident, but subsequently developed a large inferior wall pseudoaneurysm that was incidentally detected on a magnetic resonance imaging (MRI) scan (Figure 1) that had been performed for an unrelated problem. The MRI demonstrated that the neck of the pseudoaneurysm was 5.9 cm in diameter whereas the body measured 8.8 x 9.9 cm in maximum dimension. A chest radiograph revealed a markedly enlarged cardiac silhouette (Figure 2). The intraoperative transgastric transesophageal echocardiography (TEE) short-and long-axis images showed a giant LV pseudoaneurysm that encompassed the entire basal and mid-myocardial segments of the inferior wall (Figures 3A and 3B). Left ventricular ejection fraction was reduced concomitant with moderate tricuspid (not shown) and severe mitral valve regurgitation (Figure 4). The patient was taken to the operating room for repair of the LV pseudoaneurysm. During cardiopulmonary bypass, the pseudoaneurysm was resected, the

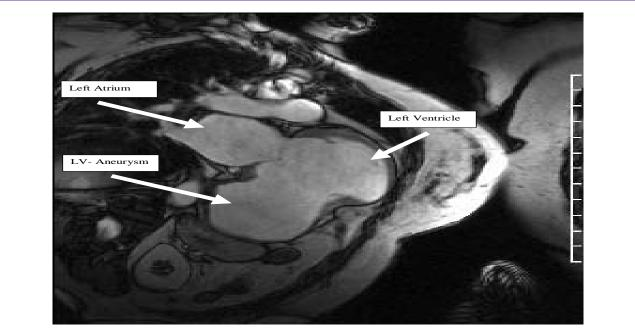

Figure 1: Magnetic resonance imaging study showing the giant left ventricular pseudoaneurysm of the inferior wall.

Austin J Anesthesia and Analgesia - Volume 2 Issue 3 - 2014 ISSN : 2381-893X | www.austinpublishinggroup.com Brzezinski et al. © All rights are reserved

Citation: Brzezinski M, Mitchell JD, Glower DD, Kukreja J, Pagel PS, et al. Giant Left Ventricular Pseudoaneurysm. Austin J Anesthesia and Analgesia. 2014;2(3): 1018.

#### Marek Brzezinski

remaining large LV defect was closed using a 4 x 6 cm Hemashield<sup>\*</sup> (Maquet Cardiovascular, Wayne, NJ) patch, and a mitral valve annuloplasty was performed. Gross inspection of the resected pseudoaneurysm revealed fibrous tissue and partially organized thrombus. The patient separated from cardiopulmonary bypass

using inotropic support. A repeat TEE examination demonstrated the patch repair (Figures 5A and 5B) and minimal residual mitral valve regurgitation (not shown). The patient's postoperative course was unremarkable.

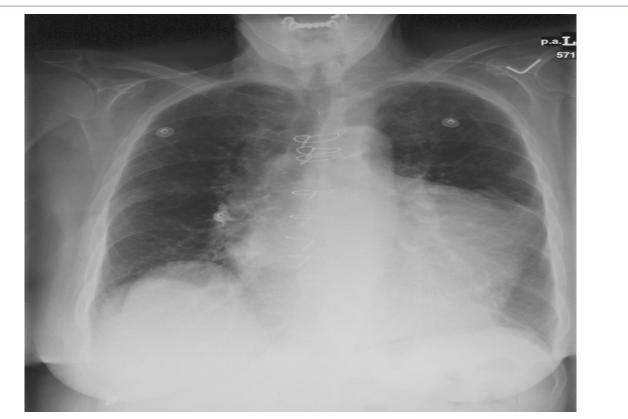

Figure 2: Posterior-anterior chest radiograph showing markedly enlarged cardiac silhouette resulting from the giant left ventricular pseudoaneurysm. Despite the significant pathology, the patient was able to complete activities of daily living without any chest pain or shortness of breath, with only infrequent episodes of mild exertional fatigue. She denied any palpitations or orthopnea.

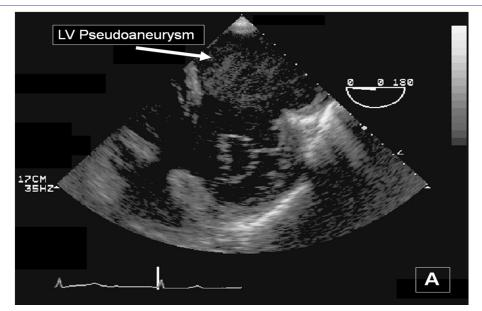

Figure 3.a: Transgastric basal short- and long-axis transesophageal echocardiography images obtained immediately below the mitral valve annulus showing the giant inferior wall left ventricular pseudoaneurysm.

#### Marek Brzezinski

### **Austin Publishing Group**

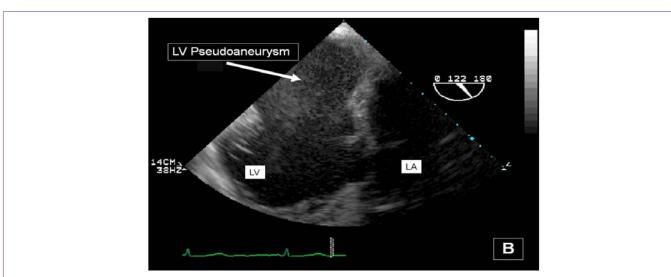

Figure 3.b: Transgastric basal short- and long-axis transesophageal echocardiography images obtained immediately below the mitral valve annulus showing the giant inferior wall left ventricular pseudoaneurysm.

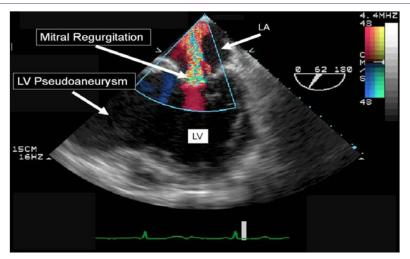

Figure 4: Midesophageal bicommissural transesophageal echocardiography image showing severe mitral regurgitation and the giant inferior wall left ventricular pseudoaneurysm.

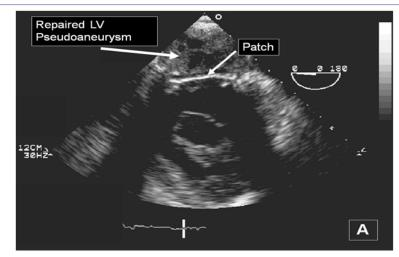

Figure 5.a: Transgastric basal short- and long-axis transesophageal echocardiography images showing patch repair of the giant inferior wall left ventricular pseudoaneurysm.

#### Marek Brzezinski

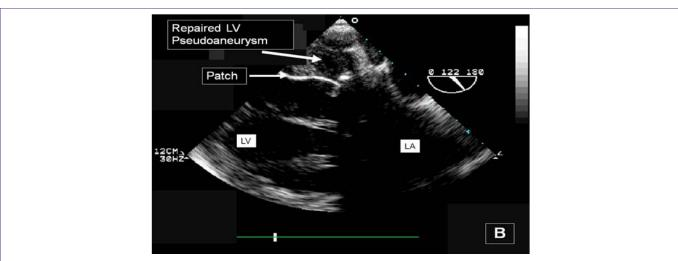

Figure 5.b: Transgastric basal short- and long-axis transesophageal echocardiography images showing patch repair of the giant inferior wall left ventricular pseudoaneurysm.

Austin J Anesthesia and Analgesia - Volume 2 Issue 3 - 2014 **ISSN : 2381-893X** | www.austinpublishinggroup.com Brzezinski et al. © All rights are reserved Citation: Brzezinski M, Mitchell JD, Glower DD, Kukreja J, Pagel PS, et al. Giant Left Ventricular Pseudoaneurysm. Austin J Anesthesia and Analgesia. 2014;2(3): 1018.